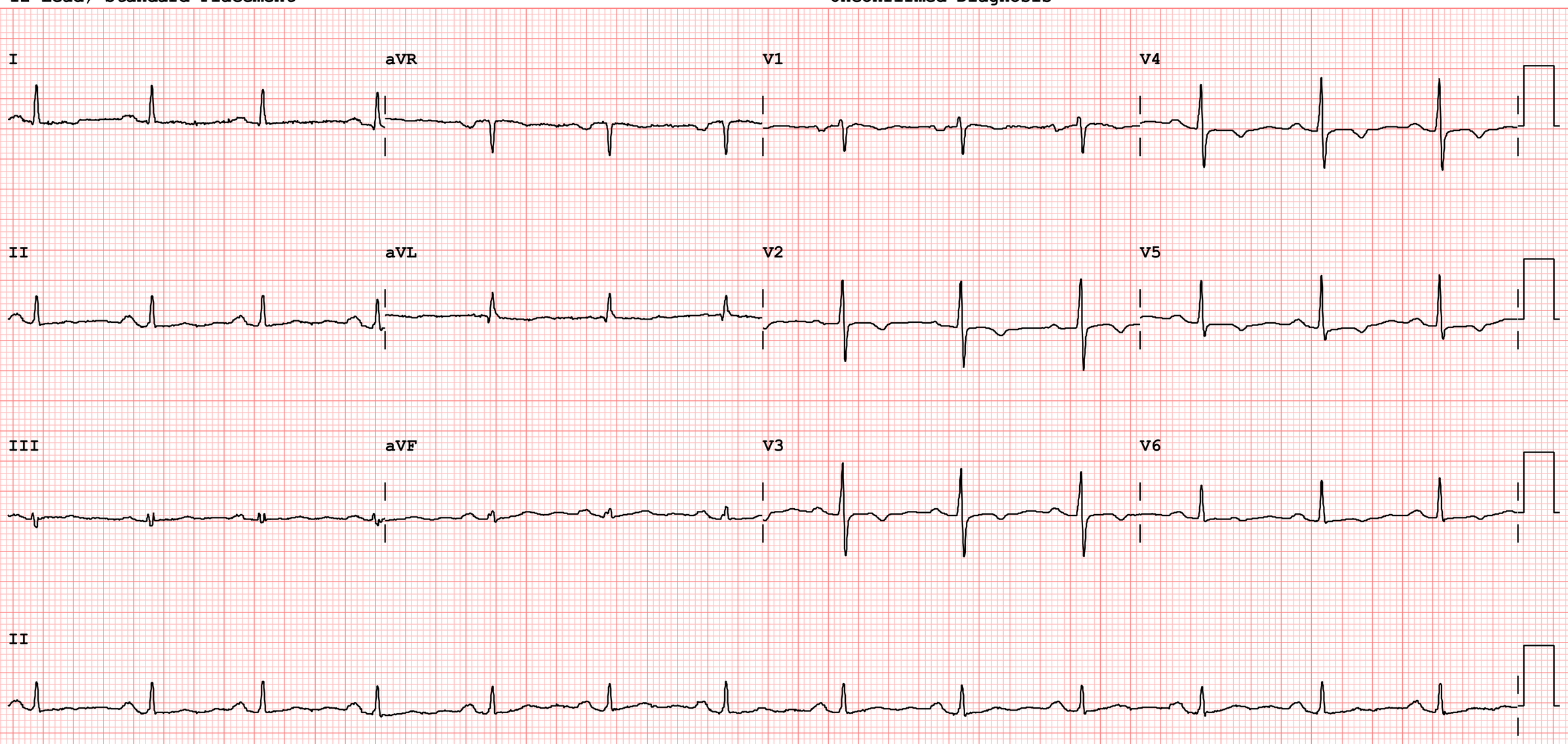
CHITTIREDDY LALITHA 16/09/2021 10:29:42

67 Years Female SRINIVASA HEART CENTRE,HNK,WGL.

Rate	78	. SINUS RHYTHM.....normal P axis, V-rate 50- 99
RR	769	. BORDERLINE LOW VOLTAGE, EXTREMITY LEADS.....all extremity leads <0.6mV
PR	179	. ABNORMAL R-WAVE PROGRESSION, EARLY TRANSITION.....QRS area>0 in V2
QRSD	96	. NONSPECIFIC T ABNRM, ANTEROLATERAL LEADS.....T <-0.10mV, I aVL V2-V6
QT	462	. PROLONGED QT INTERVAL.....QTc >500mS
QTcB	527	
QTcF	504	
--AXIS--		
P	54	
QRS	25	
T	101	

- ABNORMAL ECG -

12 Lead; Standard Placement Unconfirmed Diagnosis



Device: Speed: 25 mm/sec Limb: 10 mm/mV Chest: 10.0 mm/mV F 60~ 0.15-150 Hz 100B CL P?